

IASSTD & AIDS

INDIAN ASSOCIATION FOR THE STUDY OF
SEXUALLY TRANSMITTED DISEASES & AIDS

Secretariat

Dr. V. Mohankumar, M.D., (STD)
Secretary, IASSTD & AIDS
D-1, Senior Medical Officer's Quarters,
IRTPMCH, Perundurai,
Erode 638 053, Tamilnadu
Mobile: 98429 58850
email: vethusubha@gmail.com



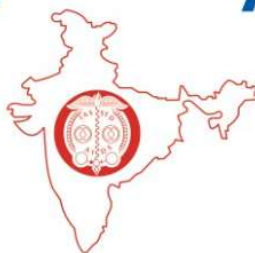

ASTICON 2024

48th National Conference of IASSTD & AIDS

Conference Secretariat

Dr. Deepika Pandhi
M.D, F.A.M.S
Organising Chairperson (ASTICON 2024)
Deptt. of Dermatology & STD
University College of Medical Science Delhi - 110095
Mobile: 9871006910
email: asticon2024@gmail.com

Dr. Deepika Pandhi
Organising Chairperson

Dr. Chandner Grover
Organising Secretary

Dr. Vineet Rehan
Conference Treasurer

Dr. Niti Khunger
Scientific Chairperson

Dr. Shikha Bansal
Scientific Secretary

Poster No.	Name	Title
1	Dr Aalia J	Clinicoetiological study on genital discharge among women attending STI clinic in a tertiary care centre in Tamil Nadu
2	Dr Aarushi Mittal	Difference in clinical manifestations of STDs in HIV positive and negative people
3	Dr Abhay Goyal	Penile beading in a Nepalese man with Latent Syphilis
4	Dr Abhinya Mohan	The rarest sequelae of labial synechiae in an antenatal woman due to herpes genitalis
5	Dr Akshay	Successfully treated cases of Behcets disease: report of two cases
6	Dr Akshay Narayan C	Donovanosis: a series of 4 cases in a non-endemic area
7	Dr Akshaykumar C	Unmasking the story of sexual abuse- a case of secondary syphilis in a preadolescent boy
8	Dr Ananya Varshney	Intestinal microsporidiosis: an overlooked cause of diarrhoea in patients with HIV/AIDS
9	Dr Anargha Reddy	Circumcision for treatment of resistant genital warts
10	Dr Anitha M.S	The white plaque lurking behind the white discharge- an interesting case report
11	Dr Anjali Birla	Hypertrophic herpes genitalis: a rare case report
12	Dr Ankita	Unusual presentations of giant molluscum contagiosum in immunocompetent adults: a case series
13	Dr Anshuman	The Diagnostic Challenge of Watering Can Penis A Case of Pseudoepitheliomatous Keratotic and Micaceous Balanitis
14	Dr Anshuman Dash	Compromised Defenses: Hypospadias and Increased Gonorrhea Susceptibility
15	Dr Aradhana Parmar	A Study of Non Venereal and Venereal Genital Dermatoses in Males Attending Skin OPD of Tertiary Care Hospital
16	Dr Arkendu Basu	Chronic sexually acquired reactive arthritis, associated with extragenital mycoplasma genitalium infection in an msm – a case Report
17	Dr Arpita Nibedita Rout	Study of current trends of prevalence and behavioral patterns of sexually transmitted diseases in a tertiary care hospital: A cross-sectional study
18	Dr Arun J Kozhupakalam	A retrospective study on clinical spectrum of syphilis from a tertiary care center
19	Dr Arushi Ghosh	Lymphangioma circumscripta of the vulva, misdiagnosed as genital Warts

IASSTD & AIDS

INDIAN ASSOCIATION FOR THE STUDY OF
SEXUALLY TRANSMITTED DISEASES & AIDS

Secretariat

Dr. V. Mohankumar, M.D., (STD)
Secretary, IASSTD & AIDS
D-1, Senior Medical Officer's Quarters,
IRTPMCH, Perundurai,
Erode 638 053, Tamilnadu
Mobile: 98429 58850
email: vethusubha@gmail.com



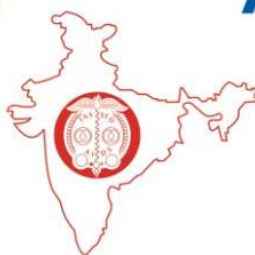

ASTICON 2024

48th National Conference of IASSTD & AIDS

Conference Secretariat

Dr. Deepika Pandhi
M.D, F.A.M.S
Organising Chairperson (ASTICON 2024)
Deptt. of Dermatology & STD
University College of Medical Science Delhi - 110095
Mobile: 9871006910
email: asticon2024@gmail.com

Dr. Deepika Pandhi
Organising Chairperson

Dr. Chandrer Grover
Organising Secretary

Dr. Vineet Rehan
Conference Treasurer

Dr. Niti Khunger
Scientific Chairperson

Dr. Shikha Bansal
Scientific Secretary

20	Dr Ashimav Deb Sharma	Prurigo nodularis with hiv infection: a distinct clinical pattern
21	Dr Avanitaben D Vasava (Solanki)	Retrospective epidemiological study of sexually transmitted diseases among gay-bisexual males
22	Dr Bharathi S	Syphilis – the great mimicker
23	Dr Bharathi S	Masson-fontana staining in chancre redux
24	Dr Bharti Aggarwal	Disseminated kaposi sarcoma with mucosal involvement in an HIV and hepatitis B coinfecting patient: a case report
25	Dr Bhavya Swarnkar	Granulomatous Secondary Syphilis: An uncommon variant!
26	Dr Bibhava Vikram Aditya	Case series on sexually transmitted infections
27	Dr Briswin Jino B. G	Nodular secondary syphilis – a rare variant
28	Dr C.Akhila	Icing out genital warts : exploring the effectiveness of cryotherapy, therapeutic efficacy of cryotherapy in genital warts
29	Dr D. Pravalika	Trichomoniasis and its association with bacterial vaginosis
30	Dr Daya Babu	Rollet's chancre - an unusual mixture
31	Dr Deepika Rawat	Atypical presentation of sexually transmitted infections: a case series
34	Dr Dhivya Bharathy	An interesting case report of concurrent syphilis and Leprosy in a young male: the double trouble
35	Dr Diksha Aswal	Study of tinea genitalis in adult female in tertiary care centre
36	Dr Edna Rodriguez	Varying morphological patterns of secondary syphilis presenter: Dr. Edna Maria Rodriguez
37	Dr Geeta Mannur	Knowledge, attitude, and practice towards hepatitis B and C virus infection among MSM attending STD Clinic Chennai: A cross sectional study
38	Dr Gireesh Babu	Stevens-Johnson syndrome secondary to phenytoin in HIV patients on art: a rare dual case report
39	Dr Gireesh Babu	Unveiling complexity: erythroderma in HIV- positive patient on art : a series of 3 cases
40	Dr Gurkim Kaur	Genital ulcer disease (primary syphilis) with warts and HIV on art
41	Dr Harsha S	The impact of dermoscopy in distinguishing genital vitiligo and lichen sclerosis: clinical insights
42	Dr Harshita Shrivastava	An atypical presentation of localised annular secondary syphilis confined to genitals: a case report

IASSTD & AIDS

INDIAN ASSOCIATION FOR THE STUDY OF
SEXUALLY TRANSMITTED DISEASES & AIDS

Secretariat

Dr. V. Mohankumar, M.D., (STD)
Secretary, IASSTD & AIDS
D-1, Senior Medical Officer's Quarters,
IRTPMCH, Perundurai,
Erode 638 053, Tamilnadu
Mobile: 98429 58850
email: vethusubha@gmail.com



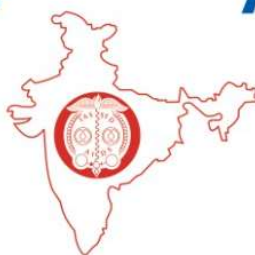

ASTICON 2024

48th National Conference of IASSTD & AIDS

Conference Secretariat

Dr. Deepika Pandhi
M.D., F.A.M.S
Organising Chairperson (ASTICON 2024)
Deptt. of Dermatology & STD
University College of Medical Science Delhi - 110095
Mobile: 9871006910
email: asticon2024@gmail.com

Dr. Deepika Pandhi
Organising Chairperson

Dr. Chandrer Grover
Organising Secretary

Dr. Vineet Rehan
Conference Treasurer

Dr. Niti Khunger
Scientific Chairperson

Dr. Shikha Bansal
Scientific Secretary

43	Dr Hitha Alu James	Current trends of various STIs in patients attending tertiary care hospital
44	Dr Jahanavi Patel	Sexually transmitted infections in female sex workers at a tertiary care centre of central India: a retrospective study
45	Dr Jeffy Mathew	Uncommon convergence: concomitant finger and genital lesions in an immunocompetent adult
46	Dr Kanchan Dochania	Prevalence of M.hominis and U.urealyticum in non-pregnant patients of Recurrent Pregnancy Loss for periconceptual counselling in South Asian region
48	Dr Kashish Arora	Connective tissue disorders in PLHIV-is it I.R.I.S.?
49	Dr Kowsalya Venkatesh	Atypical presentation of secondary syphilis mimicking Reiter's syndrome: a case report
50	Dr M Samskruthi	Addressing the ignored and neglected: Dermatoses of the vulvar area
51	Dr Malcolm Pinto	Herpes vegetans: Atypical presentation of herpes simplex infection in a Non- HIV Patient
52	Dr Manavi Gupta	Paste-Like Urethral Discharge: A Case of Candidal Urethritis and Intertrigo in a Retropositive Infant
53	Dr Mariyam Jyotish Lakra	Clinico - epidemiological profile of genital dermatoses in people living with HIV; A shifting paradigm from venereal to non venereal dermatoses
54	Dr Monika	Female patients presenting with coexisting, unrelated, two or more genital dermatoses to tertiary health care centre in south India: a cross-sectional study
55	Dr Monika V	A shiny painless ulcer on vulva: a rare case report of genital lichen planus misdiagnosed as syphilitic chancre.
56	Dr Naisargi Patel	Multiple umbilicated papules in an HIV patient : to think the common or uncommon ?
57	Dr Nandhini	Condyloma lata in female - as a sole manifestation of secondary syphilis.
58	Dr Narendra Singh	Overlapping of primary and annular secondary syphilis in a HIV patient- A case report
59	Dr Naveen M	Atypical presentation of secondary syphilis: annular scrotal plaques as the predominant manifestation - a case series
60	Dr Naveena Kumari	Refractory erythema nodosum as an unusual manifestation of syphilis: an uncommon association
61	Dr Neeharika Verma	Intriguing clinical presentation of syphilis: a case series of 5 patients
62	Dr Nidhi Yadav	Prozone phenomenon in secondary syphilis - a rare Presentation

IASSTD & AIDS

INDIAN ASSOCIATION FOR THE STUDY OF
SEXUALLY TRANSMITTED DISEASES & AIDS

Secretariat

Dr. V. Mohankumar, M.D., (STD)
Secretary, IASSTD & AIDS
D-1, Senior Medical Officer's Quarters,
IRTPMCH, Perundurai,
Erode 638 053, Tamilnadu
Mobile: 98429 58850
email: vethusubha@gmail.com



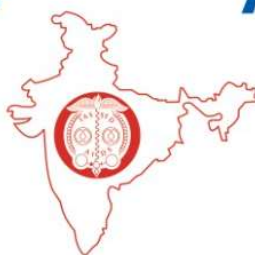

ASTICON 2024

48th National Conference of IASSTD & AIDS

Conference Secretariat

Dr. Deepika Pandhi
M.D, F.A.M.S
Organising Chairperson (ASTICON 2024)
Deptt. of Dermatology & STD
University College of Medical Science Delhi - 110095
Mobile: 9871006910
email: asticon2024@gmail.com

Dr. Deepika Pandhi
Organising Chairperson

Dr. Chander Grover
Organising Secretary

Dr. Vineet Rehan
Conference Treasurer

Dr. Niti Khunger
Scientific Chairperson

Dr. Shikha Bansal
Scientific Secretary

64	Dr Parth Rathi	Bullous hemorrhagic presentation of lichen sclerosus on the glans penis:- a case report.
65	Dr Pawani Gowda	Psoriasiform presentation of secondary syphilis: a clinical diagnostic challenge
66	Dr Payal Choithani	Lichenoid syphilis- a rare entity in a human immunodeficiency virus-positive patient
67	Dr Peratchi Selvi	Unusual presentations of secondary syphilis- a case series
68	Dr Priyanka Kute	Silent yet contagious: the stealth of syphilis
69	Dr Priyanka Thakur	Prevalence of bacterial sexually transmitted infections and their case trends from a reference centre in north India.
70	Dr Priyanshi Tyagi	Secondary syphilis re- emergence of the great imitator
71	Dr Priyathileepan	Prevalence of dermatological manifestations of HIV in a rural tertiary care centre – An observational study.
73	Dr Rajan Babu	A clinical pattern of male non-venereal genital dermatoses among patients Attending sti clinic in a rural tertiary care centre.
74	Dr Raja rajan K	A case of pityriasis lichenoides-like secondary syphilis with dermoscopic features in an immunocompetent patient- a rare case report
75	Dr Rakshith B	A diagnostic dance: Syphilis co- occurrence in Mixed Connective Tissue Disorder
77	Dr Sachin Subrahmanya K	Study on fundoscopic findings in HIV patients undergoing art treatment– a observational study.
78	Dr Sakshi Malpani	Lipschutz ulcers- a rare case presentation
79	Dr Saloni Khutate	Syphilis: Revisited
80	Dr Sampurna Dash	Socio cultural denominators of female STI patients – study from Suraksha Clinic at a tertiary care centre from northern India
81	Dr Sandhanalakshmi J	Atypical presentations of molluscum contagiosum - a case series
82	Dr Saniya Itkelwar	A case of condyloma lata
83	Dr Sapana Barsiwal	A case of disseminated cutaneous kaposi sarcoma as a presenting sign of HIV Infection
84	Dr Sayali Solunke	Non-venereal inflammatory conditions of female genitalia – a study of 34 cases
85	Dr Shivika Khanna	Premalignant and malignant conditions of male genitalia

IASSTD & AIDS

INDIAN ASSOCIATION FOR THE STUDY OF
SEXUALLY TRANSMITTED DISEASES & AIDS

Secretariat

Dr. V. Mohankumar, M.D., (STD)
Secretary, IASSTD & AIDS
D-1, Senior Medical Officer's Quarters,
IRTPMCH, Perundurai,
Erode 638 053, Tamilnadu
Mobile: 98429 58850
email: vethusubha@gmail.com



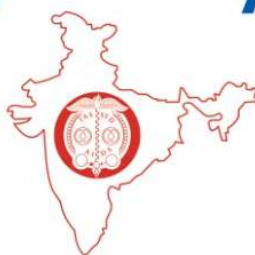

ASTICON 2024

48th National Conference of IASSTD & AIDS

Conference Secretariat

Dr. Deepika Pandhi
M.D, F.A.M.S
Organising Chairperson (ASTICON 2024)
Deptt. of Dermatology & STD
University College of Medical Science Delhi - 110095
Mobile: 9871006910
email: asticon2024@gmail.com

Dr. Deepika Pandhi
Organising Chairperson

Dr. Chandner Grover
Organising Secretary

Dr. Vineet Rehan
Conference Treasurer

Dr. Niti Khunger
Scientific Chairperson

Dr. Shikha Bansal
Scientific Secretary

86	Dr Sonam Meena	Clinicoepidemiological profile of sexually transmitted diseases and sexual behaviour in homosexuals at a tertiary care center.
87	Dr Sonam Singh	HIV, HBV, HCV, And syphilis co- infections among patients attending department of dermatology, venereology and leprosy STI clinic of a tertiary care hospital in central India
89	Dr Subhojit Ray	Anterior uveitis as an ocular manifestation of early latent syphilis: a case report.
90	Dr Sumitra Jakhar	A clinico-epidemiological study of sexually transmitted infections and evaluation of knowledge, attitude and practice towards sexual health in pregnant women and their partners at a tertiary care center
91	Dr Swaathi R	Congenital syphilis in one of twins
92	Dr Swaathi R	Is leprosy always an iris in HIV patient?
93	Dr Swati Joshi	Histoid leprosy presenting as immune reconstitution inflammatory syndrome(iris) in a patient living with human immunodeficiency virus (HIV) infection
94	Dr Tahura	Secondary Syphilis Mimicking Erythema Multiforme: The Role of Dermoscopy in Diagnosis
95	Dr Tarachand	A rare case of aids associated reiter's syndrome
96	Dr Tavneet Kaur	Atypical Herpetic Ulcers, Syphilis, and Gonococcal Pharyngitis in a Retroviral Positive Patient: A Case Report
97	Dr Thalpathi M	Various presentations of early syphilis in females: rare case series report
98	Dr Trupti Gabhane	Acquired Epidermodysplasia Verruciformis in a HIV patient- A case report
99	Dr Twinkle Shroff	Congenital syphilis - Unveiling a rare disease
100	Dr Ujjwal Rathi	Giant condyloma acuminata- a sinister cutaneous woe in HIV seropositive male
101	Dr Vidya Priyadharsini V	Knowledge, attitude and practice of condom use among men having sex with men-attending tertiary care center.
102	Dr Vishwajit Mande	Beyond STDs: Understanding Non- Venereal Genital Dermatoses
103	Dr Vivek Sharma	Clinical evaluation of patients with viral sexually transmitted infections (STIs) and the impact on quality of life
104	Dr Yasmeen	Cytolytic vaginosis and lactobacillosis: not innocent bystanders Anymore.
105	Dr Yogesh Kumar	A rare case of genital amoebic ulcers in a homosexual male

IASSTD & AIDS

INDIAN ASSOCIATION FOR THE STUDY OF
SEXUALLY TRANSMITTED DISEASES & AIDS

Secretariat

Dr. V. Mohankumar, M.D., (STD)
Secretary, IASSTD & AIDS
D-1, Senior Medical Officer's Quarters,
IRTPMCH, Perundurai,
Erode 638 053, Tamilnadu
Mobile: 98429 58850
email: vethusubha@gmail.com



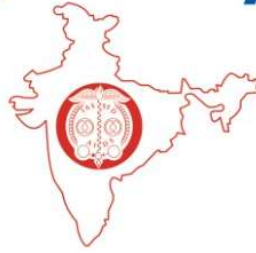

ASTICON 2024

48th National Conference of IASSTD & AIDS

Conference Secretariat

Dr. Deepika Pandhi
M.D., F.A.M.S
Organising Chairperson (ASTICON 2024)
Deptt. of Dermatology & STD
University College of Medical Science Delhi - 110095
Mobile: 9871006910
email: asticon2024@gmail.com

Dr. Deepika Pandhi
Organising Chairperson

Dr. Chander Grover
Organising Secretary

Dr. Vineet Rehan
Conference Treasurer

Dr. Niti Khunger
Scientific Chairperson

Dr. Shikha Bansal
Scientific Secretary

106	Dr Youngdenla Lepcha	Dermoscopy of white mucosal patch seen in secondary syphilis
107	Dr Yugansh Gautam	Case Series of Intraurethral Warts: A Rare Presentation of Genital HPV Infection
108	Dr Avanitaben D. Vasava (Solanki)	“Beyond STD’S KEN- saxophone penis’ - A sequelae to atypical scrotal steatocytoma multiplex suppurativum
109	Dr Bandi shravana	Coinfection of gonococcus in HSV
110	Dr Gauri Bhalchandra	A rare presentation of oral condyloma lata mimicking condyloma accuminata